



A



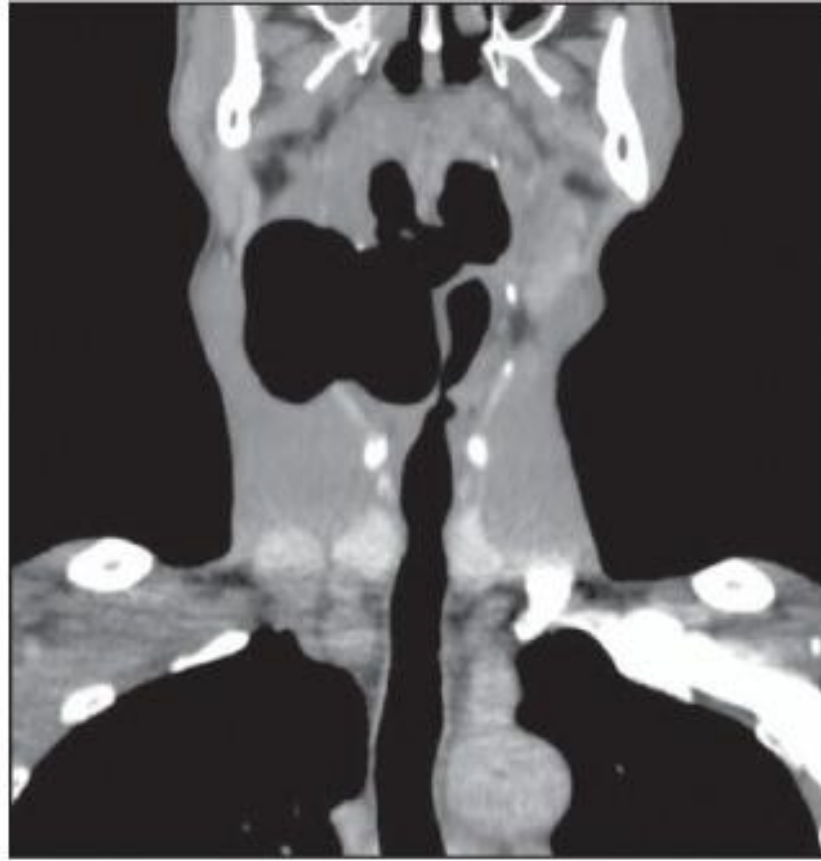

B



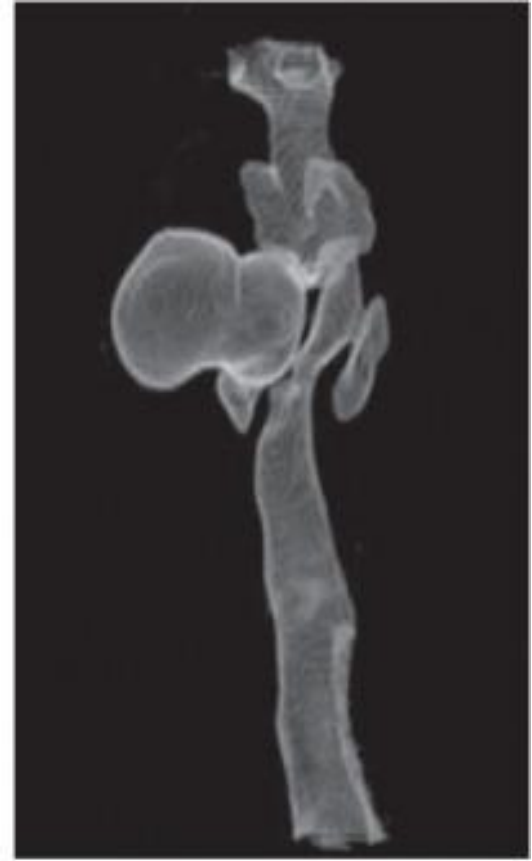

C

Figure 5. Axial multidetector CT images (**A**) and coronal reconstruction (**B**) demonstrate air-filled saccular formation communicating with the airway. Three-dimensional reconstruction with volume rendering (**C**) demonstrates laryngoceles and its relation with the airway.